

BREAKTHROUGH IN RADIOLOGY DIAGNOSIS

CASE OF : EXOSTOSIS OF FEMUR

PATIENT DETAILS

Name: KXXXX PXXXX

Age: 16 Yrs F

Investigation: XRAY KNEE

CLINICIAN DETAILS

Name: Dr XXXXX XXXXX

RADIOLOGIST DETAILS

Name: DR DHAVAL PATEL

MD , RADIOLOGIST



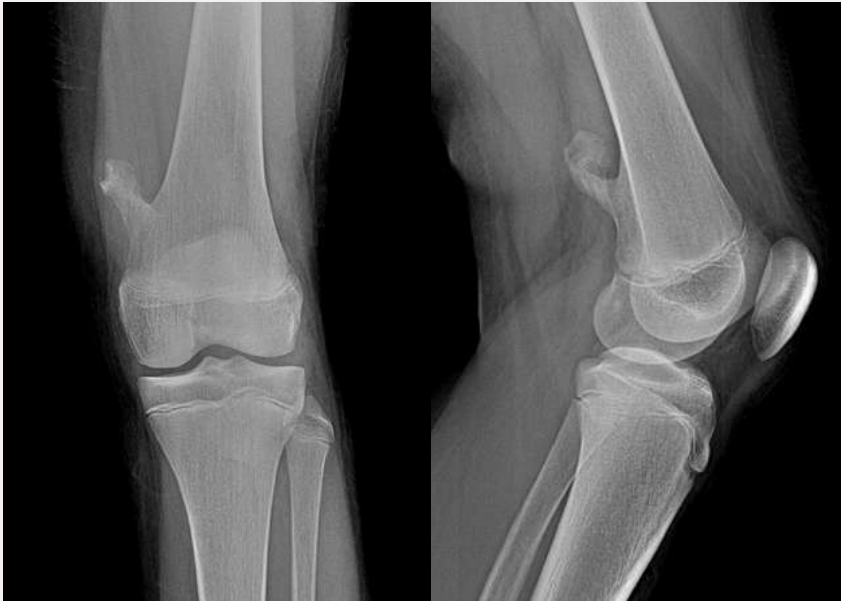

FINDINGS

1. BONY OUT GROWTHS FROM FEMURE MEDIAL ASPECT

2. P/O EXOSTOSIS

RADIOLOGICAL FINDINGS

1. THERE IS E/O BONY OUT GROWTHS ARISING FROM BOTH DISTAL FEMURS, MEDIAL ASPECT.

2. THE BONY OUT GROWTHS ARE POINTING AWAY FROM THE JOINTS . FINDINGS ARE S/O EXOSTOSIS

3. NO FRACTURE OR DISLOCATION.

4. NO BONE EROSION OR SCLEROSIS IS SEEN.



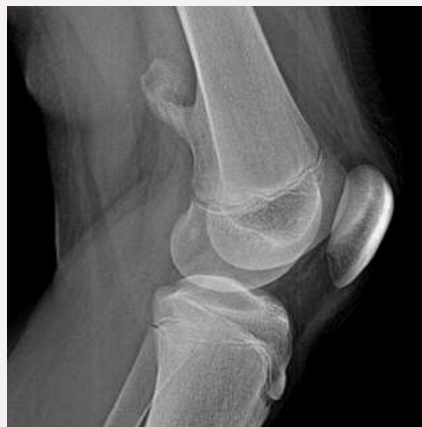

CLINICAL PROFILE

C/O KNEE JOINT PAIN MEDIAL SIDE .

PROCEDURE

X-RAY KNEE JOINT OBTAINED FROM DR SYSTEM

NOVEMBER
EDITION

www.usmanpuraimaging.com